

Content available at: <https://www.ipinnovative.com/open-access-journals>

IP Journal of Otorhinolaryngology and Allied Science

Journal homepage: <https://www.joas.co.in/>

Original Research Article

Functional and aesthetic outcome of different technique for lip reconstruction after ablative surgery of lip carcinoma at a comprehensive cancer care center in Nepal

Bajarang Prasad Sah^{1*}, Sachin Lal Shilpakar¹, Kusheshwar Sah²,
Birendra Kumar Yadav², Ujwal Rai³, Umesh Kumar Sharma⁴,
Deependra Prasad Sarraf⁵

¹Dept. of Otorhinolaryngology and Head and Neck Surgery, B&C Medical College/ Purbanchal Cancer Hospital, Birtamode Jhapa, Nepal

²Dept. of Radiation Oncology, B & C Medical college /Purbanchal cancer Hospital, Birtamode, Jhapa, Nepal

³Dept. of Pathology, B & C Medical College /Purbanchal Cancer Hospital, Birtamode, Jhapa, Nepal

⁴Dept. of Radiodiagnosis and Imaging, B & C Medical College /Purbanchal Cancer Hospital, Birtamode, Jhapa, Nepal

⁵Dept. of Clinical Pharmacology and Clinical Therapeutics, B.P. Koirala Institute of Health Sciences, Dharan, Nepal



ARTICLE INFO

Article history:

Received 10-06-2024

Accepted 17-07-2024

Available online 02-08-2024

Keywords:

Carcinoma Lip

Lip reconstruction

Local flap

Free Flap

ABSTRACT

Introduction: When treating carcinoma of the lip, surgical excision often becomes necessary to remove cancerous tissue, which subsequently requires reconstructive surgery to restore both functional integrities, like speech and swallowing, and aesthetic desirability as the lip is a prominent facial feature. Different flap techniques are employed depending on the size, location, and extent of the resection.

Objective: To evaluate the functional & aesthetic outcome of different techniques used in lip reconstruction after lip cancer ablative surgery.

Materials and Methods: A retrospective review of all patients undergoing lip reconstruction using various techniques after lip cancer ablative surgery between 2021 and 2023 were conducted at a tertiary cancer hospital. Descriptive analysis was done.

Results: Out of 17 patients, 12 were men and five were women. The mean age was 52.23 years. Out of 17 patients, primary closure using W-plasty and V-plasty technique was used in four patients, lip & commissure by Zisser Flap in one patient, lip advancement and Karapandzic flap in three patients, Bilateral Webster Bernard Flap in one patient, nasolabial flap in two patients, Bilobed Pectoralis Major Myocutaneous Flap in one patient, free radial artery forearm flap with palmaris tendon in two patients, Free Anterolateral thigh Flap in two patients and lip & mandibular reconstruction with Free Fibula Osteocutaneous flap in one patient. Oral competence was present in 15 cases and only two patients having minimal incompetence those reconstructed with anterolateral and Radial artery forearm free Flap. Aesthetic outcome was excellent in seven cases, good in six cases and satisfactory in four cases. In one case, minor wound dehiscence was present that healed spontaneously and one had seroma that resolved with serial needle aspiration. Minor grade microstoma was observed in four cases and speech problem in three cases which was minimal in severity.

Conclusion: Successful reconstruction of all type of lip defects can be attained, if as many reconstructive procedures as possible have been mastered, and an appropriate technique is used according to the lip defect.

This is an Open Access (OA) journal, and articles are distributed under the terms of the [Creative Commons Attribution-NonCommercial-ShareAlike 4.0 License](https://creativecommons.org/licenses/by-nc-sa/4.0/), which allows others to remix, tweak, and build upon the work non-commercially, as long as appropriate credit is given and the new creations are licensed under the identical terms.

For reprints contact: reprint@ipinnovative.com

* Corresponding author.

E-mail address: bpsahent@gmail.com (B. P. Sah).

1. Introduction

Lip cancer accounts for 23.6 to 30% of malignant tumors of the oral cavity.¹ Squamous cell carcinoma (SCC) is the

most common malignancy related to the lips (95%) and the lower lip is more commonly involved in comparison to upper lip (90%).² SCC of the lip is thought to be related to sun exposure.¹ However, the etiology of lip cancer is multifactorial, including exposure to sunlight, tobacco, genetic predisposition, immunosuppression and immunodeficiency.³ The accepted method of lip cancer treatment is full-thickness surgical resection of the skin, muscle and underlying mucosa to allow a safe surgical margin. In presence of poor prognostic indicators like multiple levels of positive lymph nodes, extra capsular extension of the cancer in lymph nodes, deep invasion of the primary tumor, neural and vascular invasion and tumor margins less than 5mm, tumors of the lips should be treated with surgery and postoperative radiation.⁴ Defect in the lip is treated with a variety of reconstructive techniques, depending on site, size and type of the defect. The subsequent reconstruction should satisfy two fundamental requirements: 1) to conserve labial function & maintain continence & 2) to achieve acceptable aesthetic appearance.⁵ Therefore, reconstruction of lip is a challenge to restoration of both function & aesthesia after tumor resection. This study was aimed to evaluate the functional and aesthetic outcome of different techniques used in the lip reconstruction after Lip cancer ablative surgery.

2. Material and Methods

This retrospective study was conducted in Department of Head and Neck Oncology & Reconstructive Surgery of Purbanchal Cancer Hospital a sister wing of B & C medical college from January 2021 to December 2023 after getting clearance from the institutional ethical committee. The patients with lip carcinoma treated with surgical resection leaving the defect and reconstructed with different techniques (primary, local, distant and microvascular free flap) were enrolled. Anatomic location of the lip defects (skin, vermillion, or both), thickness of the lip defect (partial thickness or full thickness), and width of the lip defect relative to the overall width of the lip were used to classify the lip defect into three categories: 1) defects less than one-third of the total lip length, 2) defects between one-third and two-thirds of total lip length, and 3) total lip defects.^{6–8} The different technique of lip reconstruction was done according to the standard operative techniques.

All patients were evaluated preoperatively by clinical examination and radiological imaging for cancer staging for treatment (tumor resection and appropriate neck dissection followed by radiotherapy and/or chemotherapy those patients having oncological indication after histopathological report). Preoperative and postoperative and subsequent follow up photographic documentation were done. The functional and aesthetic results were evaluated at the end of 12 weeks. Oral competence, lip mobility, and sensations were used for functional assessment. The

patients were asked to evaluate the subjective overall function of the reconstructed oral commissure in terms of speech integrity and oral competence) with four grades (4 -excellent; 3- good; 2- satisfactory; 1- poor).

For aesthetic assessment, followings methods were used: i) lip appearance at rest (symmetrical or asymmetrical), ii) size of the lip in a horizontal and vertical direction, iii) status of oral stoma (severe microstomia, moderate microstomia, or normal stoma), iv) commissure (acute or obtuse), v) scar aesthetics in nasolabial and mentolabial crease and vi) size of new vermillion to available old residual vermillion. Two surgeon's assessment and comments as well as patients' comments were also taken into consideration for aesthetics outcomes with four grades (4-excellent; 3- good; 2- satisfactory; 1- poor). Descriptive analysis of the data was performed using the statistical package software SPSS 16.0 (SPSS Inc., Chicago, IL, USA).

3. Results

There were 17 patients i.e. 12 male and 5 females. The patient age range between 34 and 91 years (mean age was 52.23 year). Lower lip had tissue defects in 16 cases and involved commissure in eight cases. Out of the 17 patients, five patients had a defect size up to 1/3, six patients had a defect size of 1/3 to 2/3 and six patients had a defect size >2/3.

Out of 17 patients four patients had primary closure by W plasty and V platy technique (Figure 1), one patient lip & commissure by Zisser Flap (Figure 2), three patients lip advancement and Karapandzic flap (Figures 3, 4 and 5), one patient Bilateral Webster Bernard Flap (Figure 6), two patients nasolabial flap (Figure 7), one patient bilobed pectoralis major myocutaneous flap (Figure 8), two patients free radial artery fore- arm flap with palmaris tendon (Figures 9 and 10), two patients with free anterolateral thigh flap in which facia lata was used to make a sling in one case (Figure 11) and one patient lip & mandibular reconstruction with free fibula osteocutaneous flap (Figure 12). The patients' characteristics, reconstructive techniques, tissue defect location and size, functional and aesthetic outcome, and complications are shown in Table 1.

Out of 17 patients the functional outcomes were: 14 patients had good Oral competence and three patients had slight incompetence during taking foods, six patients had developed microstomia those were reconstructed with local flap and five patients experienced disturbance in some degree of speech integrity. Aesthetic outcome was excellent in seven cases, good in six cases and satisfactory in four cases. In one case, we had minor wound dehiscence that healed spontaneously, one had seroma and resolved with serial needle aspiration and two patients had developed hypertrophic scar.

Table 1: The patients' characteristics, reconstructive techniques, tissue defect location and size, functional and aesthetic outcome, and complications (n=17)

SN	Age/Sex	Defect size	location	Relation to commissure	Reconstructive techniques	Complication	Functional Outcome	Speech problem	Aesthetic outcome
1.	91/M	1/3 rd	Central, lower lip	Not involved	W- Plasty	Nil	Microstoma NO	competence No	Excellent
2.	34/F	< 1/3 rd	Right. Lower lip	Involved	Right Zisser Flap	Nil	NO	competence No	Excellent
3	42/M	1/3 rd – 2/3 rd	Right central lower lip	Not involved	Bilateral Karapandzic Flap	Hypertrophic scar	Moderate	competence No	Good
4	40/F	1/3 rd – 2/3 rd	Central upper lip	Not involved	Bilateral reverse Karapandzic Flap	Hypertrophic scar	Moderate	competence No	Good
5	43/M	1/3 rd – 2/3 rd	Left lower lip	Involved	Right Karapandzic flap + and Left Estlander flap	Nil	Moderate	competence Minimal	Satisfactory
6	60/M	>2/3 rd	Left central lower lip	Involved	Bilateral Webster Bernard Flap	Minor wound dehiscence healed spontaneously	NO	competence No	Excellent
7	57/M	1/3 rd	Left Upper lip	Involved	Left Bilobed Pectoralis Major	Nil	Moderate	Slight incompetence	Satisfactory
8	45/M	>1/3 rd >2/3 rd	Lower lip Right lower lip	Involved	Major Bilobed Pectoralis free flap	Nil	NO	Slight incompetence	Good
9.	51/M	>2/3 rd (100%)	Lower li p	Involved	Free Fibula Osteocutaneous Flap	Nil	No	competence Minimal	Satisfactory
10	62/M	>2/3 rd	Lower lip	Involved	Left Radial forearm free Flap	Nil	No	competence No	Good
11.	47/M	>2/3 rd	Lower lip	Involved	Flap with Palmaris tendon sling	Seroma	Moderate	Slight incompetence	Satisfactory
12.	53/F	1/3 rd	Lower lip	Not involved	Anterolateral Thigh (ALT) Flap	Nil	No	competence No	Excellent
13.	56/F	1/3 rd – 2/3 rd	Lower lip	involved	W plasty Nasolabial Flap	Nil	No	competence No	Excellent
14.	61/M	1/3 rd – 2/3 rd	Lower lip	involved	Nasolabial Flap	Nil	No	competence No	Good
15.	46/M	1/3 rd – 2/3 rd	Lower lip	Not involved	Bilateral Karapandzic Flap	Nil	Minor	competence No	Good
16.	51/F	< 1/3 rd	Lower Lip	Not involved	V plasty	Nil	No	competence No	Excellent
17	49/M	< 1/3 rd	Lower Lip	Not involved	V plasty	Nil	No	competence No	Excellent



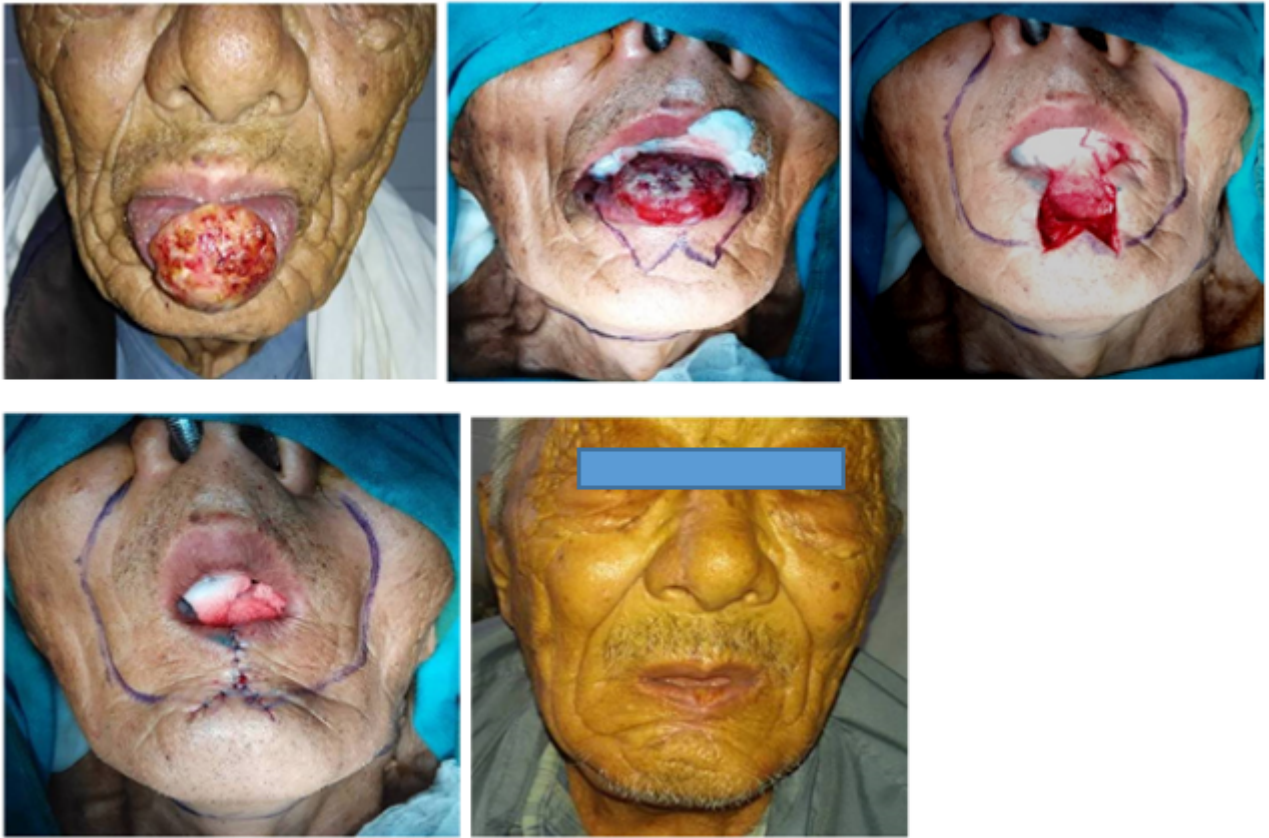

Figure 1: Lip reconstruction with W-plasty



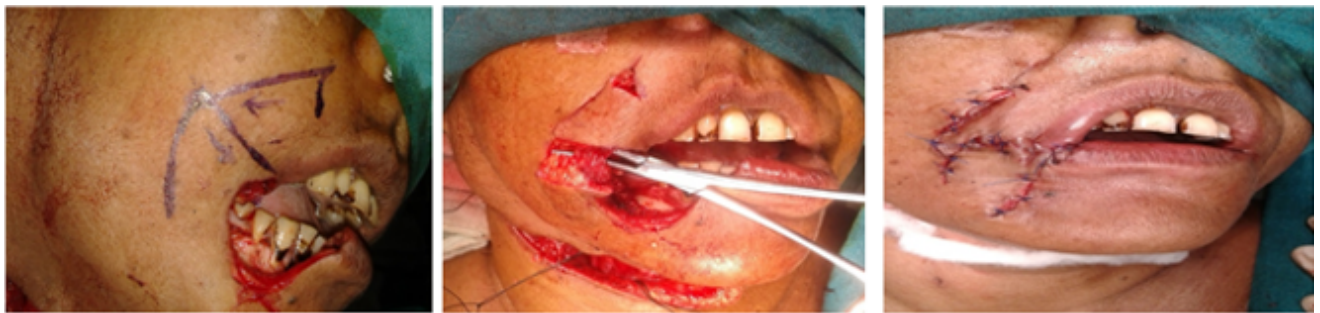

Figure 2: Lip reconstruction with Zisser Flap



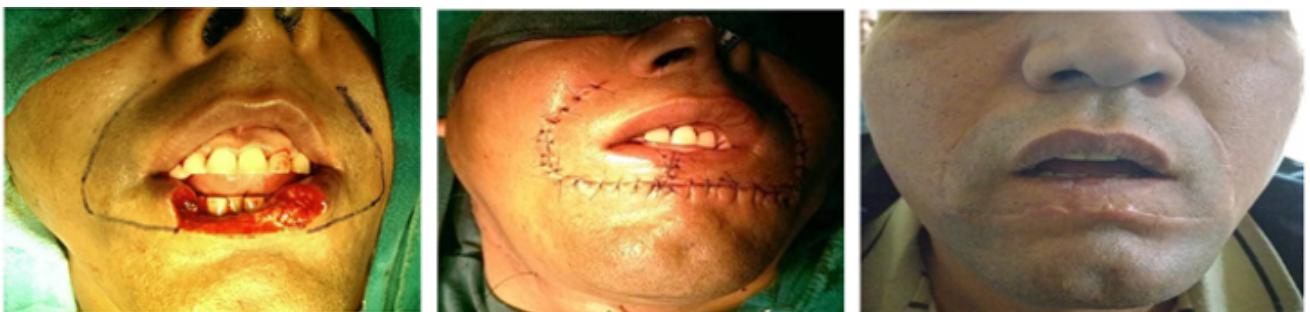

Figure 3: Lip reconstruction with Karapandzic Flap

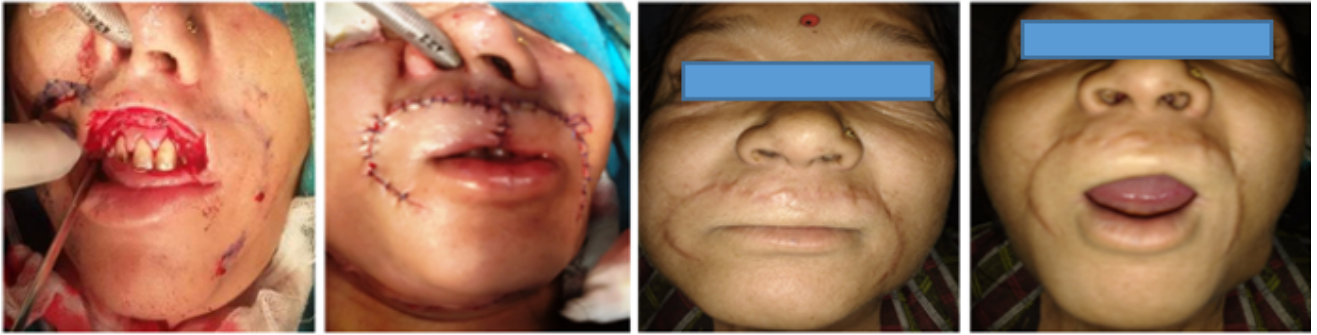

Figure 4: Lip reconstruction with karapandzic flap



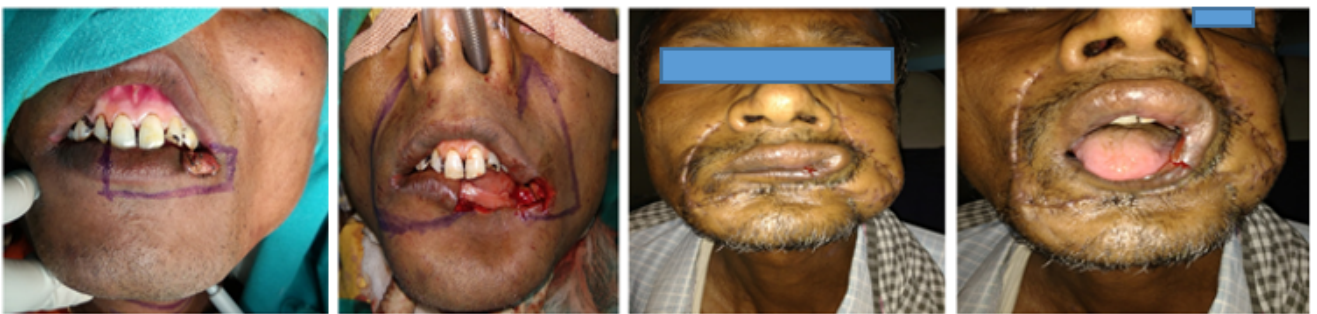

Figure 5: Lip reconstruction with Rt. Karapandzic flap + Lt. Estlander flap



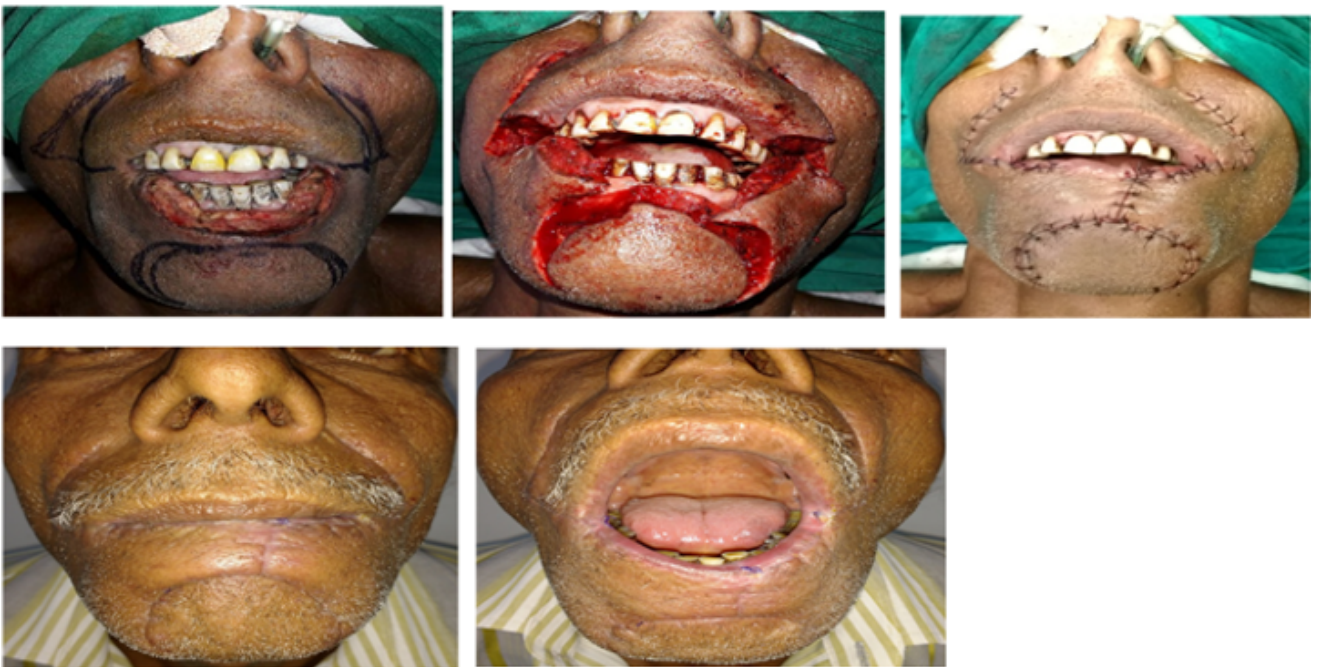

Figure 6: Lip reconstruction with webster bernard flap



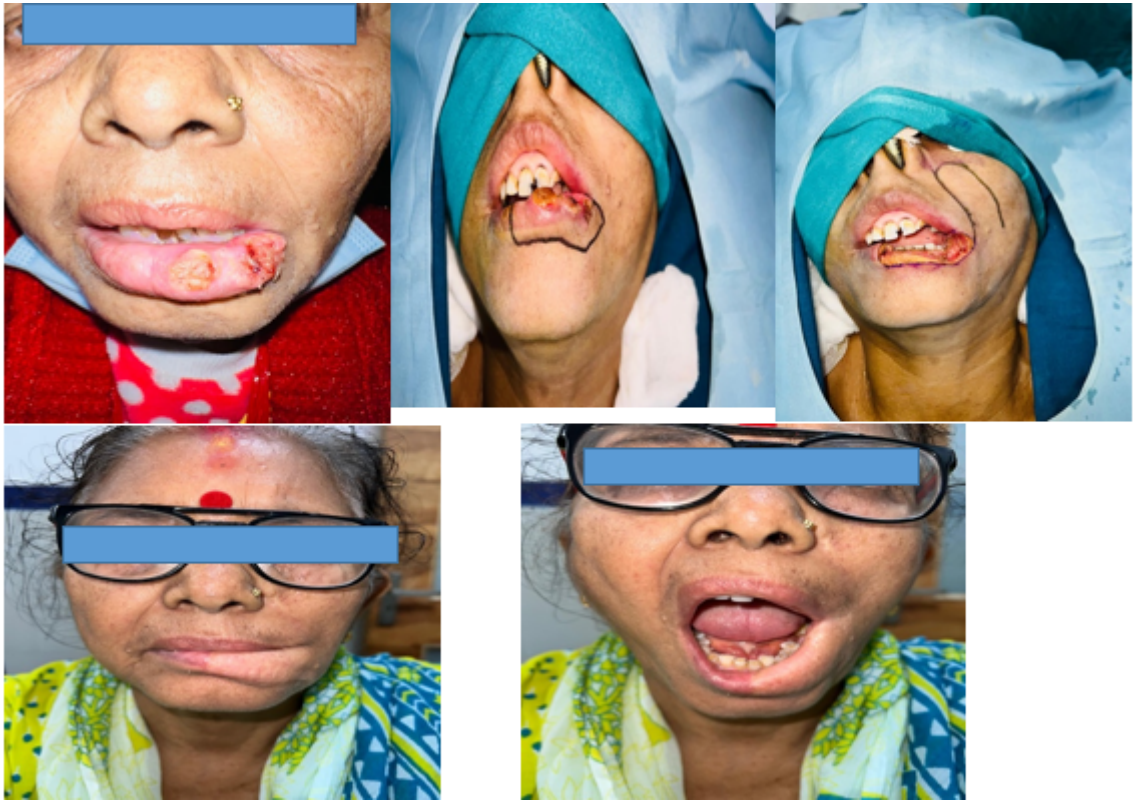

Figure 7: Lip Reconstruction with nasolabial flap



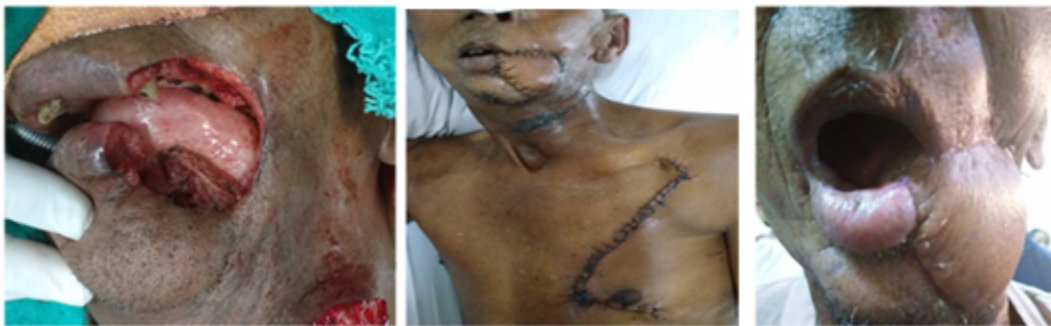

Figure 8: Lip with commissural reconstruction with Bipedal Left PMMC Flap



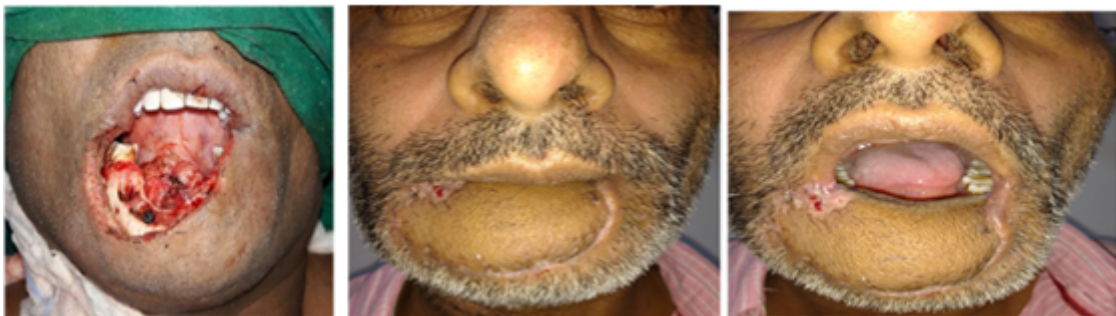

Figure 9: Near total lip reconstruction with left radial forearm free flap

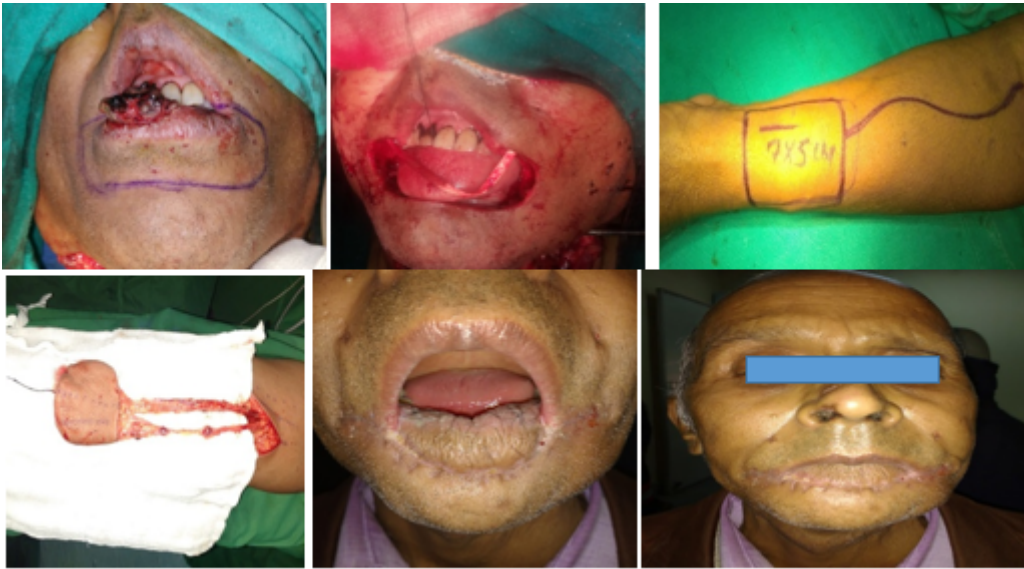

Figure 10: Total lip reconstruction with radial forearm free flap with palmaris tendon sling

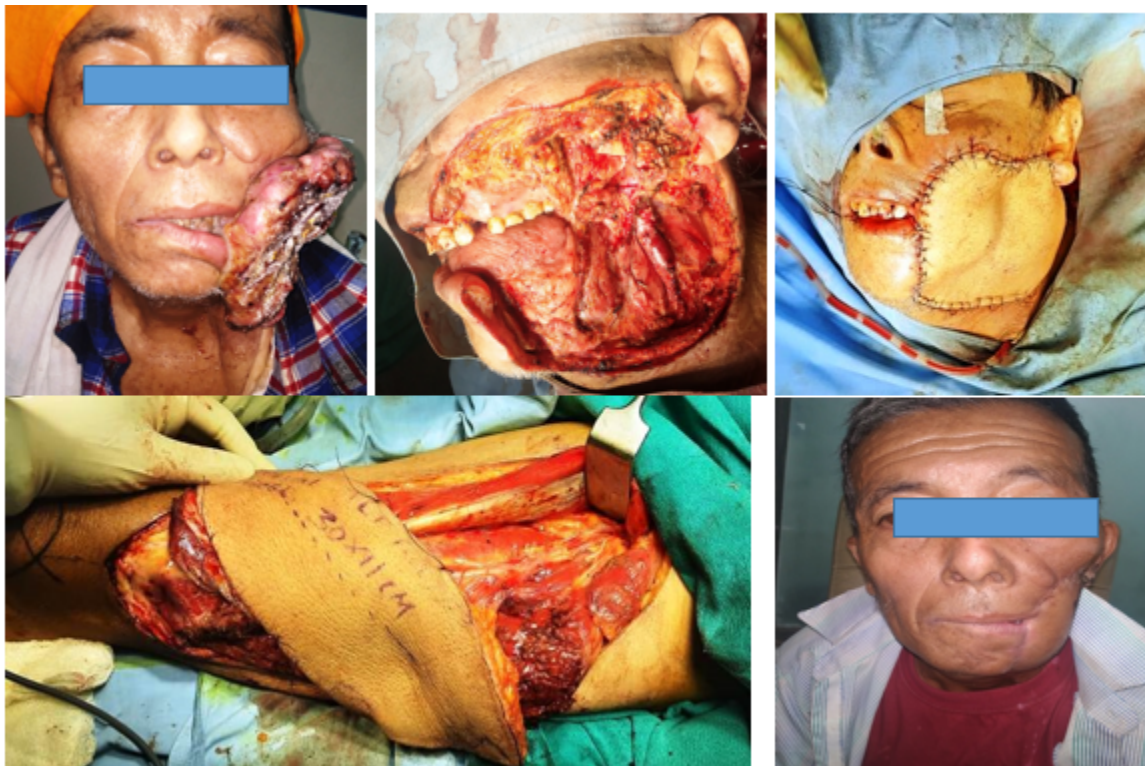

Figure 11: Lip with commissural reconstruction with anterolateral thigh alap



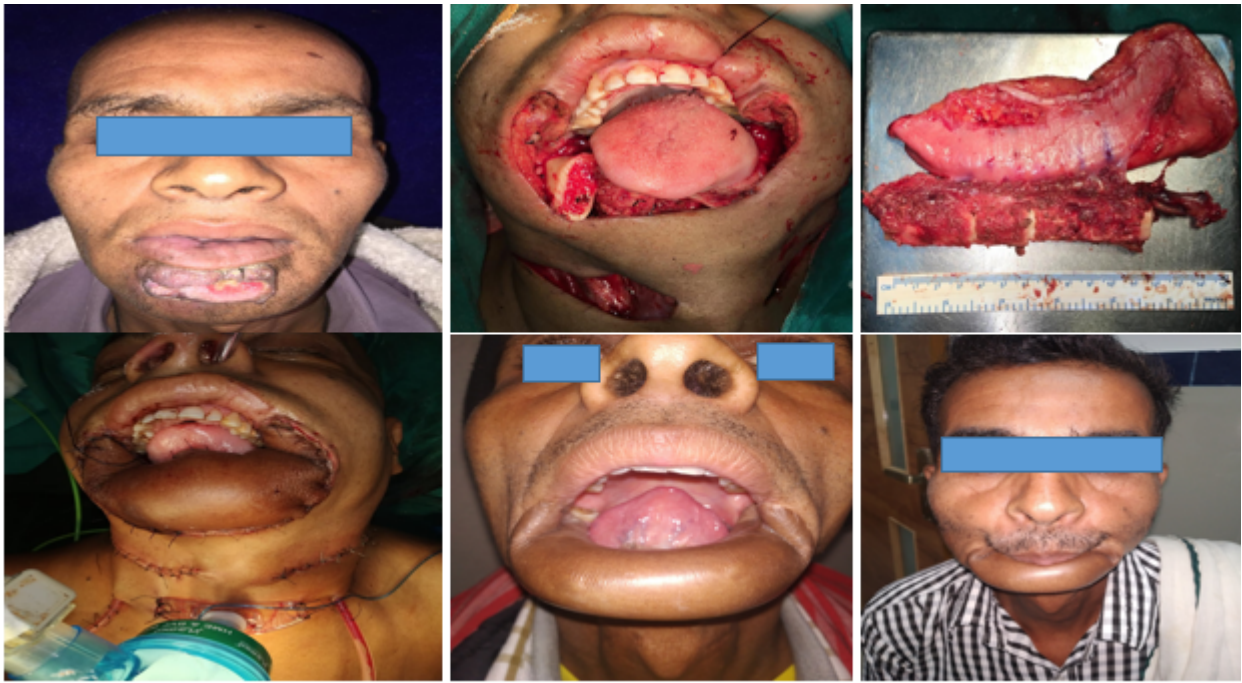

Figure 12: Lip with commissural reconstruction with fibula osteocutaneous free flap

4. Discussion

Lips play an important role in speech, swallowing and facial expression and facial cosmetics⁹. The reconstruction of lip secondary to ablative surgery requires careful planning so as to restore the normal function by reestablishing oral competence, maintaining adequate mouth opening, maintain the mobility of lips, preserve sensation and aesthetics.^{9,10}

Following lip resection, reconstruction by applying the principle of like for like should be followed whenever possible. However, this may not be easily achievable with large defects and when there is scarcity of tissues of similar qualities. Nevertheless, the method of lip reconstruction should aim at maintaining sphincter function which prevents sialorrhea, acquiring an adequate mouth opening, achieving an aesthetically pleasing outcome and skin coverage.¹¹

Full-thickness defects repair consists of reconstitution of skin, muscle, and mucosa. In case of defects involving less than one-third of the lip, primary closure is usually possible without following “tight lip” or significant microstomia.⁸ The V excision, followed by primary synthesis, should be the first option to repair defects affecting up to 30% of the lower lip,^{5,9,12–18} In this study 4 patients of defects affecting up to 1/3 of the lip, reconstructed with primary sutures, V excisions were performed in 2 and 2 patients, in which a W excision was performed (Figure 1).

When more than 1/3 of the lip is lost, the local flaps are the best options for reconstruction.[5,9,12-91]^{5,9,12–38} The most commonly used techniques, which offer good

results, are the use of rotation and advancement flaps in the oral commissure, such as the Karapandzic flaps,²⁰ as well as lip transfer flaps such as the Abbé²¹ and Estlander²² flaps. In present study, 3 patients lip reconstructed with Karapandzic flaps in which Estlander flap used in one (Figures 3, 4 and 5). In those patients with good skin laxity Karapandzic flap is a viable option for medium to large sized full thickness defects as it provides single stage reconstruction with good oral competence and normal sensation; however, lip asymmetry and microstomia are notable. It is a single stage flap that can be used for the lower and upper lip and has good sensation and oral competence; however, it is associated with microstomia.^{10,23,24} In this study also microstomia seen in all three cases of Karapandzic flap reconstruction patients. Undoubtedly, the oral commissure is the most difficult region to reconstruct from a functional and aesthetic point of view.²⁵ Reconstruction of a vertically oriented commissural defect by means of combined cheek-skin advancement and an intraoral mucosal flap was first described in 1975 by Zisser.²⁶ The Bernard–von Burow–Webster procedure is a headway fold with the extraction of cutaneous triangles. Webster strategy is generally utilized for lower lip absconds more than 80%.^{27,28} We were able to get quite acceptable functional and aesthetic results in patient of our study (Figure 6).

Nasolabial flap can be used for large full thickness lip defects in case of intolerable microstomia; it is also useful in commissural defects with buccal mucosal lesion that needs cover after excision. Vermilion mismatch is obvious

and the flap is generally made thin to match the remaining lip tissue bulk. Central defect and single lip lateral defect usually don't have problem of incompetence.²⁹ We got good functional and aesthetic results in patient of our study (Figure 7). It has been reported that free flap successfully was used in total lip reconstruction with excellent results.^{30–32} As donor site tissue is different from oral tissue, the free flap is largely limited about oral function and aesthetic outcomes. A single-stage reconstruction of total lip defects including affected areas of cheek and/or chin is achieved with micro-vascular reconstruction. For reconstruction of the entire lower lip, fasciocutaneous flaps (e.g., radial forearm and anterolateral thigh flaps) have proven to be reliable.^{33–36} In case if intolerable microstomia, free radial artery forearm flap with or without palmaris longus sling are used for total lip defect, lip defect along with buccal mucosal defect and less local tissue for reconstruction. Lip defect along with involvement of commissure leads to oral incompetence. However, incorporation of palmaris longus sling in central and whole lip defect had good oral competence in our study. Similar findings were also reported by Özdemir et al. in which all patients had good oral competence, sensation and acceptable aesthetic results.³⁷

The use of free revascularized osteo-cutaneous flaps (e.g., fibula or iliac crest flaps) permits reconstruction of large composite defects of the lip and mandible.³⁸ In present study, five patients lip reconstruction done with free flap i.e. two patients free radial artery forearm flap with palmaris tendon (Figures 9 and 10), two patients with Free Anterolateral thigh Flap in which facia Lata was used to make a sling in one case (Figure 11) and one patient lip & mandibular reconstruction with Free Fibula Osteocutaneous flap (Figure 12) with good functional and aesthetic results.

5. Conclusion

The selection of flap technique for lip reconstruction after carcinoma resection depends on multiple factors, including defect size, patient-specific considerations, and long-term goals. Local flaps often provide good aesthetic outcomes and adequate function for smaller defects, while regional and free flaps are preferable for extensive reconstructions to ensure functional integrity. Achieving a balance between functional efficacy and aesthetic acceptability is paramount, with individualized treatment planning being essential for optimal patient satisfaction.

6. Source of Funding

None.

7. Conflict of Interest

None.

References

1. Rena W, Lia Y, Liua C, Qianga C, Zhang L, Gaoa L, et al. Surgical management of squamous cell carcinoma of the lower lip: an experience of 109 cases. *Med Oral Patol Oral Cir Bucal*. 2014;19(4):398–402.
2. Williams EF, Hove C. Lip Reconstruction. *Semin Plast Surg*. 2002;22(4):634–45.
3. Devisscher JG, Waal ID. Etiology of cancer of the lip. A review. *Int J Oral Maxillofac Surg*. 1998;27:199–203.
4. David L. Tumors of the Lips, Oral Cavity and Oropharynx. Mathes S, editor. Elsevier; 2006. p. 159–80.
5. Neligan PC. Strategies in lip reconstruction. *Clin Plast Surg*. 2009;36(3):477–85.
6. Harris L, Higgins K, Enepekides D. Local flap reconstruction of acquired lip defects. *Curr Opin Otolaryngol Head Neck Surg*. 2012;20(4):254–61.
7. Burusapat C, Pitiseree A. Advanced squamous cell carcinoma involving both upper and lower lips and oral commissure with simultaneous reconstruction by local flap: a case report. *J Med Case Rep*. 2012;6:23.
8. Lubek JE, Ord RA. Lip Reconstruction. *Oral Maxillofac Surg Clin North Am*. 2013;25:203–17.
9. Baumann D, Robb G. Lip reconstruction. *Lip Reconst Se-min Plast Surg*. 2008;22:269–80.
10. Ebrahimi A, Maghsoudnia GR, Arshadi AA. Prospective comparative study of lower lip defects reconstruction with different local flaps. *J Craniofac Surg*. 2011;22(6):2255–64.
11. Luce EA. Reconstruction of the lower lip. *Clin Plast Surg*. 1995;22:109–30.
12. Anvar BA, Evans BC, Evans GR. Lip Reconstruction. *Plast Reconstr Surg*. 2007;120(4):57–64.
13. Langstein H, Robb G. Lip and perioral reconstruction. *Clin Plast Surg*. 2005;32(3):431–76.
14. Siqueira EJ, Alvarez GS, Laitano FL, Martins P, Oliveira MP. Estratégias em reconstrução do lábio inferior. *Rev Bras Cir Plást*. 2012;27(4):536–77.
15. Renner GJ. Local flaps in facial reconstruction. St. Louis: Mosby; 2008. p. 1–16.
16. Pepper JP, Baker SR. Local flaps: cheek and lips reconstruction. *JAMA Facial Plast Surg*. 2013;15(5):374–82.
17. Dupin C, Metzinger S, Rizzuto R. Lip reconstruction after ablation for skin malignancies. *Clin Plast Surg*. 2004;31(1):69–85.
18. Dediol E, Luksić I, Virag M. Treatment of squamous cell carcinoma of the lip. *Coll Antropol*. 2008;32(2):199–202.
19. Sbalchiero JC, Anlicoara R, Cammarota MC, Leal P. Reconstrução labial: abordagem funcional e estética após ressecção tumoral. *Rev Soc Bras Cir Plást*. 2005;20(1):40–45.
20. Karapandzic M. Reconstruction of lip defects by local arterial flap. *Br J Plast Surg*. 1974;27(1):93–100.
21. R A. A new plastic operation for the relief of deformity due to double harelip. *Plast Reconstr Surg*. 1968;42(5):481–484.
22. Estlander J. Eine Methode, aus der einen Lippe Substanzverluste der anderen zu ersetzen. *Arch Klin Chir*. 1872;14:622–622.
23. Dadhich AS, Shah S, Saluja H, Tandon P, More V. 2017. Available from: DOI:10.4103/ams.ams_127_17.
24. Coppit GL, Lin DT, Burkey BB. Current concepts in lip reconstruction. *Curr Opin Otolaryngol Head Neck Surg*. 2004;12(4).
25. Clossmann JJ, Pogrel MA, Schmidt BL. Reconstruction of perioral defects following resection for oral squamous cell carcinoma. *J Oral Maxillofac Surg*. 2006;64:367–374.
26. Zisser G. A contribution to the primary reconstruction of the upper lip and labial commissure following tumour excision. *J Maxillofac Surg*. 1975;3:211–217.
27. Konstantinovic VS. Refinement of the Fries and Webster modifications of the Bernard repair of the lower lip. *Br J Plast Surg*. 1996;49:462–467.
28. Wechselberger G, Gurunluoglu R, Bauer T, Piza-Katzer H, Schoeller T. Functional lower lip reconstruction with bilateral cheek

- advancement flaps: revisitation of Webster method with a minor modification in the technique. *Aesthetic Plast Surg*. 2002;26:423–431.
29. Shaikh AI, Khan AH, Tated S, Khubchandani N. Functional and aesthetic outcome of different methods of reconstruction of full thickness lip defects. *GMS Interdiscip Plast Reconstr Surg DGPW*. 2022;11.
 30. Daya M, Nair V. Free radial forearm flap lip reconstruction: a clinical series and case reports of technical refinements. *Ann Plast Surg*. 2009;62:361–368.
 31. Furuta S, Sakaguchi Y, Iwasawa M, Kurita H, Minemura T. Reconstruction of the lips, oral commissure, and full-thickness cheek with a composite radial forearm palmaris longus free flap. *Ann Plast Surg*. 1994;33:544–551.
 32. Keskin M, Sutcu M, Tosun Z, Savaci N. Reconstruction of total lower lip defects using radial forearm free flap with subsequent tongue flap. *J Craniofac Surg*. 2010;21:349–51.
 33. Carroll CM, Pathak I, Irish J, Neligan PC, Gullane PJ. Reconstruction of total lower lip and chin defects using the composite radial forearm–palmaris longus tendon free flap. *Arch Facial Plast Surg*. 2000;2:53–59.
 34. Jeng SF, Kuo YR, Wei FC, Su CY, Chien CY. Total lower lip reconstruction with a composite radial forearm–palmaris longus tendon flap: a clinical series. *Plast Reconstr Surg*. 2004;113:19–23.
 35. Sadove RC, Luce EA, Mcgrath PC. Reconstruction of the lower lip and chin with the composite radial forearm–palmaris longus free flap. *Plast Reconstr Surg*. 1991;88:209–223.
 36. Takada K, Sugata T, Yoshiga K, Miyamoto Y. Total upper lip reconstruction using a free radial forearm flap incorporating the brachioradialis muscle: report of a case. *J Oral Maxillofac Surg*. 1987;45:959–62.
 37. Ozdemir R, Ortak T, Kocer U, Celebioglu S, Sensoz O, Tiftikcioglu YO. Total lower lip reconstruction using sensate composite radial forearm flap. *J Craniofac Surg*. 2003;14:393–405.
 38. Godefroy WP, Klop WM, Smeele LE, Lohuis PJ. Free-flap reconstruction of large full-thickness lip and chin defects. *Ann Otol*

Rhinol Laryngol. 2012;121:594–603.

Author biography

Bajarang Prasad Sah, Associate Professor   <https://orcid.org/0000-0001-7985-8402>

Sachin Lal Shilpakar, Consultant   <https://orcid.org/0009-0003-4958-0413>

Kusheshwar Sah, Consultant   <https://orcid.org/0000-0003-2317-7397>

Birendra Kumar Yadav, Consultant   <https://orcid.org/0009-0008-3106-7247>

Ujwal Rai, Consultant   <https://orcid.org/0000-0002-0945-002X>

Umesh Kumar Sharma, Consultant   <https://orcid.org/0000-0003-2566-2345>

Deependra Prasad Sarraf, Additional Professor   <https://orcid.org/0000-0002-1434-2699>

Cite this article: Sah BP, Shilpakar SL, Sah K, Yadav BK, Rai U, Sharma UK, Sarraf DP. Functional and aesthetic outcome of different technique for lip reconstruction after ablative surgery of lip carcinoma at a comprehensive cancer care center in Nepal. *IP J Otorhinolaryngol Allied Sci* 2024;7(2):35–44.